BEST AVAILABLE COPY



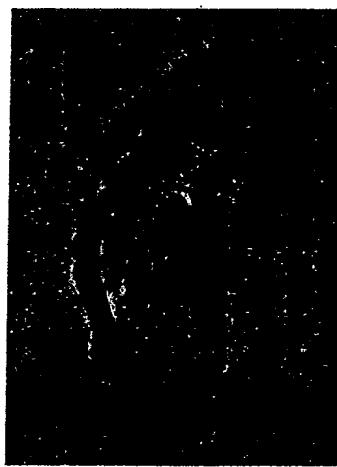

Extensive hair loss



Submaxillary and plantar
erosion and scab-formation

FIG 4 Phenotypes of the recipient mice